





□□□□ 1MCP/IP □□□2MCP□PIP □□□3MCP □□□□□□□□

□ 2□□□□□□ XP

Image



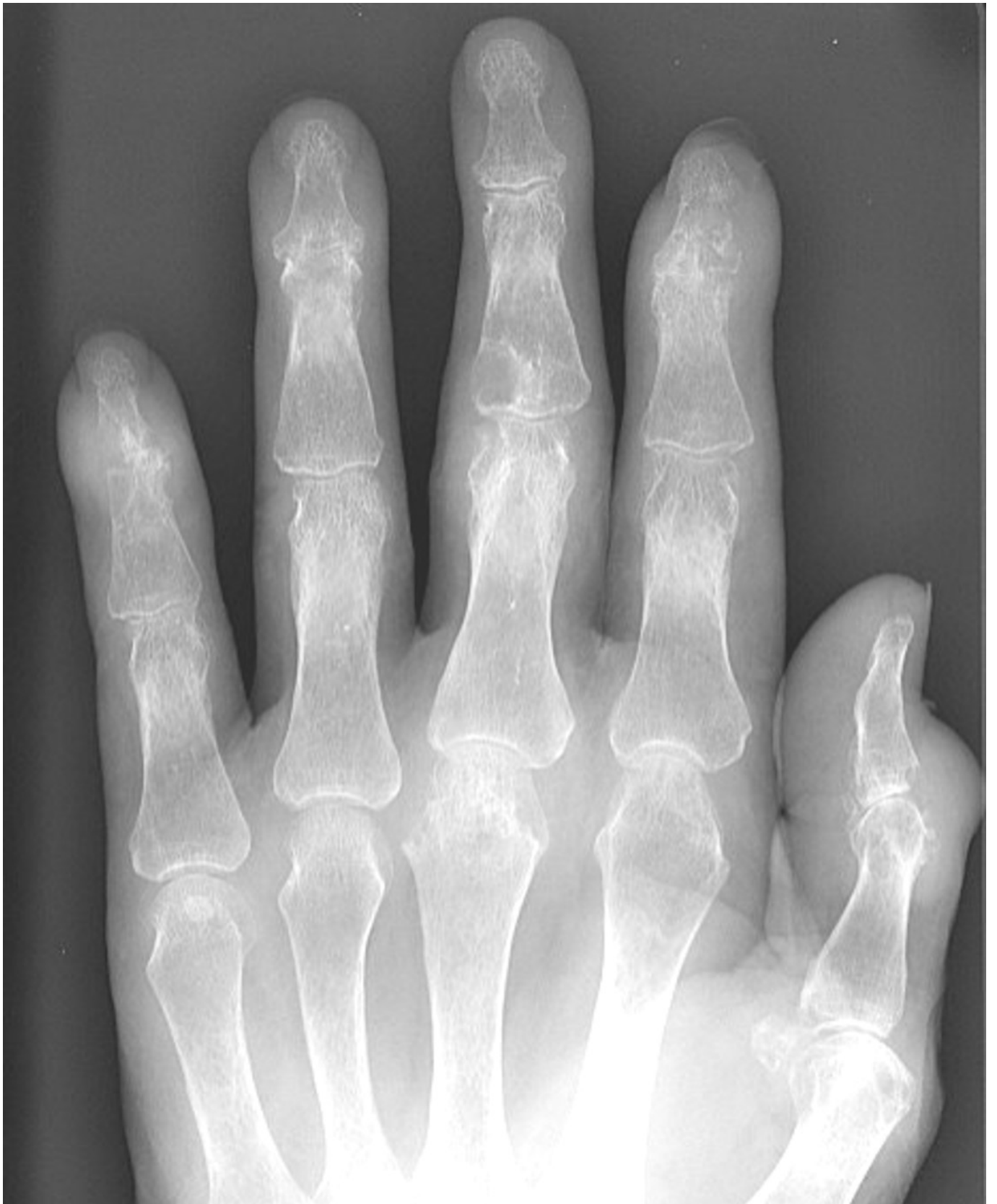

Figure 3: Anteroposterior (AP) radiograph of the hand and wrist. The image shows the metacarpals and phalanges of the five fingers. The distal radius and ulna are visible at the bottom. The bones appear well-aligned with no obvious fractures or dislocations. The joint spaces are clear, and the soft tissue outlines are visible.

CTX00042JG0002  
2024年10月

〇〇〇〇〇〇〇〇 〇〇〇〇〇〇〇〇  
〇〇〇〇〇〇

〇〇〇〇〇〇〇〇〇〇〇〇〇〇〇〇〇〇

〇〇〇〇〇〇

---

**Source URL:** [https://www.pro.novartis.com/jp-ja/support/lecture/joint\\_finding/case010](https://www.pro.novartis.com/jp-ja/support/lecture/joint_finding/case010)